

Broomfield VascLab		
Hosp Number	Consultant YOW	Date exam 25-04-2019

LOWER LIMB COLOUR DUPLEX VENOUS ASSESSMENT

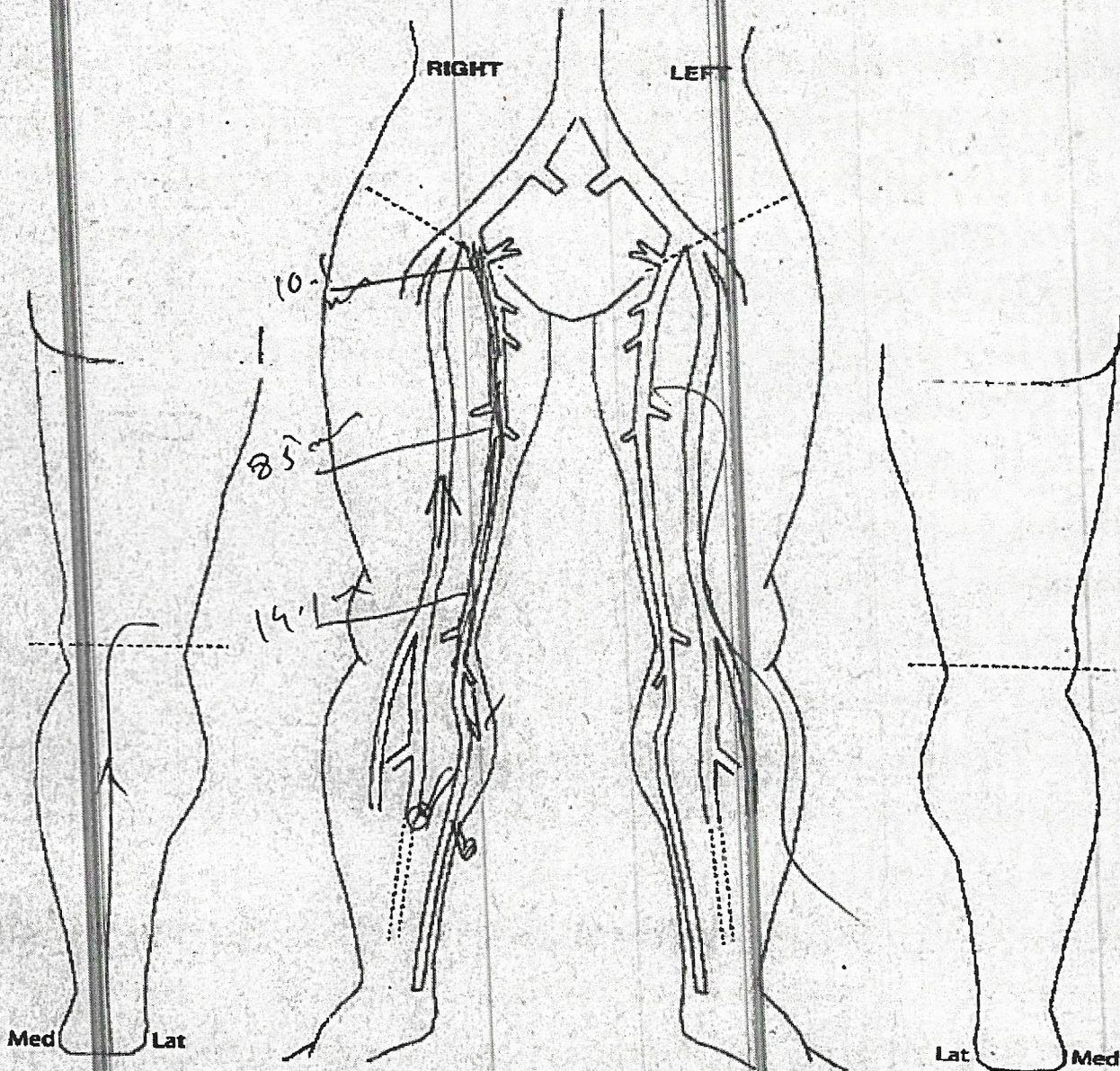

Right Leg;

LSV is thrombosed from SFJ to Knee (diameter 8.5mm to 14.1mm). The thrombus is organised with partial recanalization and incompetent.. Thrombus is not extending in to the Femoral vein. Below knee LSV is incompetent and drain in to perforators at mid calf . SSV and Deep veins patent and competent
There is also 10mmx20mm bakers cyst detected.

Scan performed and reported by: Ikhlaz Rana

IR